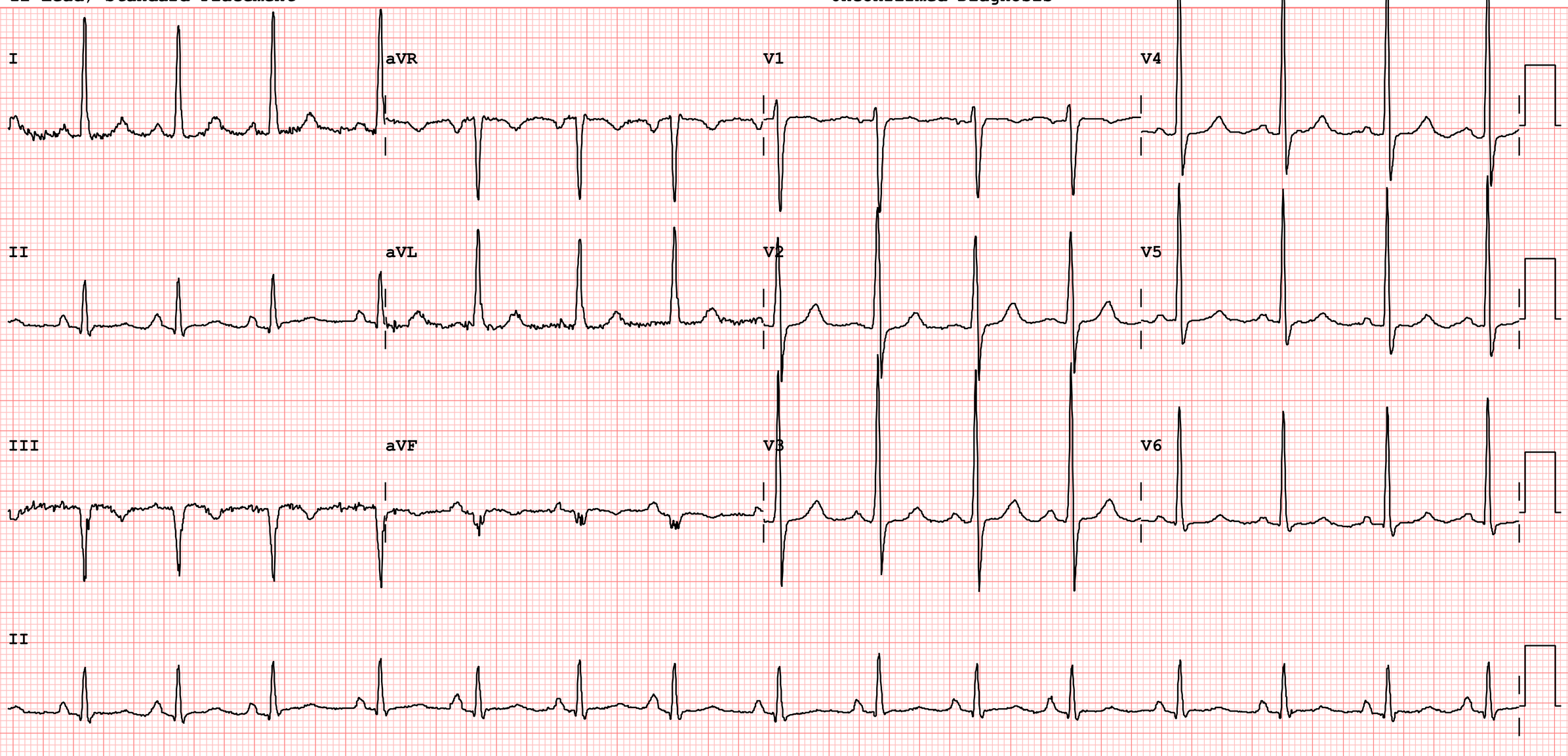
KOTARI LAKSHMI PRASANNA 17/02/2024 12:12:39

60 Years Female SRINIVASA HEART CENTRE,HNK,WGL.

Rate	91	. SINUS RHYTHM.....normal P axis, V-rate 50- 99
RR	659	. ABNORMAL R-WAVE PROGRESSION, EARLY TRANSITION.....QRS area>0 in V2
PR	178	. LEFT VENTRICULAR HYPERTROPHY.....multiple voltage criteria
QRSD	103	. INFERIOR INFARCT, AGE INDETERMINATE.....Q>35mS, T neg, II III aVF
QT	372	. BASELINE WANDER IN LEAD(S) V6
QTcB	458	
QTcF	427	
--AXIS--		
P	40	
QRS	-14	
T	-8	

- ABNORMAL ECG -

12 Lead; Standard Placement Unconfirmed Diagnosis



Device: Speed: 25 mm/sec Limb: 10 mm/mV Chest: 10.0 mm/mV F 60~ 0.15-150 Hz 100B CL P?